## CORRESPONDENCE

**Open Access** 



# Deleterious effects of catecholamine administration in acute heart failure caused by unrecognized Takotsubo cardiomyopathy

Michael Dandel<sup>1,2\*</sup> and Roland Hetzer<sup>2,3</sup>

## Abstract

The potential life-threatening consequences of catecholamine use for emergency circulatory support in Takotsubo cardiomyopathy-related acute heart failure is a major challenge in cardiovascular emergences. In their recent work in BMC Cardiovascular Disorders Ansari U. et al. demonstrated the harmful effects of catecholamines on the outcome of patients with Takotsubo cardiomyopathy. Concerning this matter we emphasize the usefulness of speckle-tracking-derived echocardiography for early recognition of an acute phase of a Takotsubo syndrome in order to avoid the deleterious effects of a catecholamine therapy in patients with Takotsubo-associated acute heart failure.

**Keywords:** Acute heart failure, Catecholamines, Etiopathogenesis, Diagnosis, Myocardial infarction, Speckle-tracking echocardiography, Takotsubo cardiomyopathy

### Main text

We read with great interest the publication by Ansari U. et al. [1], in which the authors report on the clinical outcomes associated with catecholamine use in patients with Takotsubo cardiomyopathy, also known as the Takotsubo syndrome (TTS). The special value of this large and comprehensive study is that it convincingly demonstrated the harmful effects of catecholamine therapy on the outcome of hemodynamically unstable patients with TTS.

Although the etiopathogenesis of TTS is still under debate, the role of catecholamines appears central to the pathophysiology of TTS. There is increasing evidence that the reversible change in left ventricular (LV) shape (apical ballooning) associated with potentially life-threatening LV dysfunction, which characterize the acute phase of TTS reflect an uncommon myocardial response to sympathetic

\* Correspondence: mdandel@aol.com

<sup>2</sup>Deutsches Herzzentrum Berlin, Augustenburger Platz 1, 13353 Berlin, Germany

Full list of author information is available at the end of the article

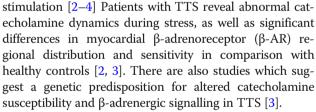

Catecholamines are still the first-line therapeutics in cardiogenic shock following acute myocardial infarction (MI), but are absolutely contraindicated in TTS patients, regardless of the severity of hemodynamic compromise. The potentially life-threatening consequences of catecholamine use for emergency circulatory support if the underlying cause of acute LV dysfunction is unrecognized TTS are therefore the main problem that can derive from diagnostic errors [2, 4, 5].

Clinically (including laboratory tests), electrocardiographically, and even echocardiographically using only conventional echocardiographic techniques, TTS-related acute LV disorders closely mimic acute apical MI and without coronary angiography data these two etiopathogenically different diseases are almost indistinguishable. The only helpful conventional echocardiography signs



© The Author(s). 2018 **Open Access** This article is distributed under the terms of the Creative Commons Attribution 4.0 International License (http://creativecommons.org/licenses/by/4.0/), which permits unrestricted use, distribution, and reproduction in any medium, provided you give appropriate credit to the original author(s) and the source, provide a link to the Creative Commons license, and indicate if changes were made. The Creative Commons Public Domain Dedication waiver (http://creativecommons.org/publicdomain/zero/1.0/) applies to the data made available in this article, unless otherwise stated.

<sup>&</sup>lt;sup>1</sup>German Centre for Heart and Circulatory Research (DZHK), Partner site Berlin, Berlin, Germany

which indicate that any sympathomimetic treatment can be deleterious are the detection of mitral valve systolic anterior movement (SAM) and high LV outflow tract (LVOT) pressure gradients. However, even during acute stress-induced LV dysfunction, LVOT obstruction because of mitral valve SAM is not evident in all patients with TTS [6]. On the other hand, in the majority of TTS-related cases of life-threatening acute heart failure (HF), emergent pharmacologic or even mechanical circulatory support is necessary already before a coronary angiography becomes possible. In such situations, speckle-tracking-derived echocardiography (STE), which is currently largely available, can be particularly beneficial to avoid diagnostic errors with dangerous impact on therapeutic decision-making. The advantages of STE are its ability to differentiate between active and passive movement of ventricular wall segments, and to detect deformation (i.e. contraction) in a visually akinetic wall segment plus to evaluate components of myocardial contractile function, such as longitudinal myocardial shortening, that cannot be visually assessed. It was observed that even in severe TTS-related acute LV dysfunction with visually clearly akinitic apical anterior regions, the two-dimensional longitudinal strain pattern usually indicates myocardial viability in the visually akinetic wall segments [4, 5]. In the acute phase of TTS, STE-derived longitudinal strain recordings can show asynchrony and dyssynergy in early systole, but in end systole, similar regional longitudinal peak strain values with normal end-systolic synchrony can be observed even in functionally severely impaired ventricles [5]. In such cases, the avoidance of catecholamines as well as the early use of extracorporeal membrane oxygenation (ECMO) in clinically highly unstable patients can be life saving. According to our experience, the initial use of a ventricular assist device should be avoided as far as possible because few days of ECMO support in combination with  $\beta$ -blocker therapy are usually sufficient to ensure the recovery from TTS-related acute LV failure. STE also indicates that the akinetic appearance and ballooning of the LV apex might be not only a consequence of more impaired myocardial contractility in this region. Already before the routine use of STE it was postulated that the apical hypokinesia in the acute phase TTS is caused mainly by the high wall stress induced by high levels of circulating catecholamines [7]. Indeed, during catecholamine therapy of acute HF in a patient with initially unrecognized TTS, along with the aggravation of a catecholamine-induced dynamic LVOT obstruction, the systolic circumferential wall stress ( $\sigma_c$ ) reached up to 7 times higher value in the apex than in basal regions [4]. Such an increase in apical  $\sigma_c$  can be high enough to oppose circumferential myocardial fiber shortening which mainly generates the visible inward movement in this region and thus could explain the visually akinetic appearance of the apical regions in spite of the unequivocal prove of myocardial viability provided by the longitudinal strain data [4, 5]. Such a massive increase in apical wall stress could also explain LV ruptures that can occur in the acute phase of TTS [8]. All these insights regarding the diagnostic and therapeutic particularities of TTS allow for two important conclusions to be drawn:

- Transthoracic echocardiography can be useful for early distinction between TTS and acute apical MI if attention is focused on regional myocardial function using the advantages of strain imaging.
- (2) In patients with life-threatening acute HF, before coronary angiography becomes possible, echocardiography including also STE can identify a highly probable acute phase of TTS and in such patients, if absolutely necessary, any administration of cathecholamines should be continuously monitored by echocardiography and immediately stopped if the signs for TTS become more evident.

#### Abbreviations

ECMO: Extracorporeal membrane oxygenation; HF: Heart failure; LV: Left ventricle; LVOT: Left ventricular outflow tract; MI: Myocardial infarction; SAM: Systolic anterior movement; STE: Speckle-tracking-derived echocardiography; TTS: Takotsubo syndrome;  $\beta$ -AR:  $\beta$ -adrenoreceptor;  $\sigma_c$ : Circumferential wall stress

#### Authors' contributions

MD wrote the manuscript, and RH was involved in critically reviewing the manuscript and made appropriate corrections. Both authors approved the final manuscript.

#### Ethics approval and consent to participate

Not applicable.

#### Consent for publication

Not applicable.

#### Competing interests

The authors declare that they have no competing interests.

#### Publisher's Note

Springer Nature remains neutral with regard to jurisdictional claims in published maps and institutional affiliations.

#### Author details

<sup>1</sup>German Centre for Heart and Circulatory Research (DZHK), Partner site Berlin, Berlin, Germany. <sup>2</sup>Deutsches Herzzentrum Berlin, Augustenburger Platz 1, 13353 Berlin, Germany. <sup>3</sup>Cardio Centrum Berlin, Berlin, Germany.

#### Received: 30 April 2018 Accepted: 3 July 2018 Published online: 11 July 2018

#### References

- Ansari U, El-Battrawy I, Fastner C, et al. Clinical outcomes associated with catecholamine use in patients diagnosed with Takotsubo cardiomyopathy. BMC Cardiovasc Disord. 2018;18(1):54.
- Akashi YJ, Nakazawa K, Sakakibara M, et al. The clinical features of takotsubo cardiomyopathy. QJM. 2003;96(8):563–73.
- Borchert T, Hübscher D, Guessoum Cl, et al. Catecholamine-dependent β-adrenergic signaling in a pluripotent stem cell model of TakotsuboCardiomyopathy. J Am Coll Cardiol. 2017;70(8):975–91.

- Dandel M, Lehmkuhl HB, Schmidt G, et al. Striking observations during emergency catecholamine treatment of cardiac syncope in a patient with initially unrecognized Takotsubo cardiomyopathy. Circ J. 2009;73:1543–6.
- Dandel M, Lehmkuhl H, Knosalla C, Hetzer R. Left ventricular wall motion abnormality and myocardial dysfunction in stress cardiomyopathy: new pathophysiological aspects suggested by echocardiography. Int J Cardiol. 2009;135(2):40–3.
- Sharkey SW, Lesser JR, Zenovich AG, Maron MS, Lindberg J, Longe TF, et al. Acute and reversible cardiomyopathy provoked by stress in women from the United States. Circulation. 2005;111:472–9.
- Merli E, Sutcliffe S, Gori M, Sutherland GG. Tako-Tsubo cardiomyopathy: new insights into the possible underlying pathophysiology. Eur J Echocardiogr. 2006;7:53–61.
- Akashi YJ, Tejima T, Sakurada H, Matsuda H, Suzuki K, Kawasaki K, et al. Left ventricular rupture with Takotsubo cardiomyopathy. Mayo Clin Proc. 2004; 79:821–4.

#### Ready to submit your research? Choose BMC and benefit from:

- fast, convenient online submission
- thorough peer review by experienced researchers in your field
- rapid publication on acceptance
- support for research data, including large and complex data types
- gold Open Access which fosters wider collaboration and increased citations
- maximum visibility for your research: over 100M website views per year

#### At BMC, research is always in progress.

Learn more biomedcentral.com/submissions

