CASE REPORT

Open Access

A noteworthy clue for diagnosing non-STelevation myocardial infarction by computed tomography without ECG synchronization: a case report



Tetsuya Nomura^{*}^(D), Satoshi Tasaka, Kenshi Ono, Yu Sakaue, Naotoshi Wada, Natsuya Keira and Tetsuya Tatsumi

Abstract

Background: Although timely coronary intervention can result in markedly improved clinical outcomes of patients with acute coronary syndrome (ACS), non-ST-elevation (NSTE)-ACS is sometimes difficult to accurately diagnose.

Case presentation: A 52-year-old woman complained of acute chest pain with sudden onset. Both electrocardiography (ECG) and echocardiography showed normal results, and we urgently needed to make a differential diagnosis among critical illnesses such as acute coronary syndrome and nonischemic cardiovascular life-threatening diseases. Contrast-enhanced computed tomography (CT) without ECG synchronization showed evidence of neither aortic dissection nor pulmonary embolism, but regionally reduced contrast enhancement in the posterior myocardium, which were suggestive of myocardial ischemia. Emergency coronary angiography demonstrated severe stenosis of the left circumflex artery, and we achieved favorable revascularization with drug-eluting stent deployment.

Conclusions: We diagnosed a patient with NSTE-ACS in whom contrast-enhanced CT without ECG synchronization was effective for visualization of reduced myocardial perfusion, suggesting ischemic heart disease.

Keywords: Non-ST-elevation acute coronary syndrome, Contrast-enhanced computed tomography, Electrocardiography synchronization, Myocardial perfusion, Percutaneous coronary intervention

Background

When we encounter patients with acute chest pain, it is essential to make a prompt differential diagnosis among critical illnesses such as acute coronary syndrome (ACS), acute aortic dissection, and acute pulmonary embolism (PE). Though ACS is associated with relatively high morbidity and mortality, it is well-known that timely reperfusion therapy can result in markedly improved clinical outcomes [1]. However, non-ST-elevation-ACS (NSTE-ACS) is sometimes difficult to accurately diagnose, which

* Correspondence: t2ya821@yahoo.co.jp

Department of Cardiovascular Medicine, Kyoto Chubu Medical Center, 25, Yagi-Ueno, Yagi-cho, Nantan City, Kyoto 629-0197, Japan



often means that the opportunity to perform reperfusion therapy in timely manner is missed. A normal electrocardiography (ECG) does not exclude NSTE-ACS and occurs in 1 to 6% of those patients [2]. A normal ECG may be associated with left circumflex (LCX) or right coronary artery lesions, which can be electrically silent.

Case presentation

A 52-year-old woman was admitted to our hospital complaining of persistent chest symptom with sudden onset. The symptom was an anterior chest squeezing with cold sweat and slight difficulty in breathing, which did not show symptom migration. She was a current smoker,

© The Author(s). 2020 **Open Access** This article is licensed under a Creative Commons Attribution 4.0 International License, which permits use, sharing, adaptation, distribution and reproduction in any medium or format, as long as you give appropriate credit to the original author(s) and the source, provide a link to the Creative Commons licence, and indicate if changes were made. The images or other third party material in this article are included in the article's Creative Commons licence, unless indicated otherwise in a credit line to the material. If material is not included in the article's Creative Commons licence and your intended use is not permitted by statutory regulation or exceeds the permitted use, you will need to obtain permission directly from the copyright holder. To view a copy of this licence, visit http://creativecommons.org/licenses/by/4.0/. The Creative Commons Public Domain Dedication waiver (http://creativecommons.org/publicdomain/zero/1.0/) applies to the data made available in this article, unless otherwise stated in a credit line to the data.

but had no other cardiovascular risk factors. Her blood pressure was 112/72 mmHg, and pulse was 79/min and regular. Her body mass index was 22.6. No particular finding was noted on physical examination, and laboratory data showed a positive sign of Troponin T and increased level of leucocytes $(13,180/\mu L)$ (Table 1). No significant sign of cardiac ischemia was noted on twelve-lead ECG (Fig. 1a). A chest X-ray showed a normal cardiothoracic ratio (42.0%) and absence of pulmonary congestion (Fig. 1b). The left ventricular wall motion was within normal limits and neither apparent valvular disorder nor a finding of pressure overload on the right side of the heart was seen on ultrasound echocardiography (UCG). We performed contrast-enhanced computed tomography (CT) without ECG synchronization, and detected evidence of neither aortic dissection nor PE. On the other hand, regionally reduced contrast enhancement in the posterior myocardium was clearly shown on axial CT images (Fig. 2). This CT image analysis was assessed using a window width and level of 300/50 Hounsfield units and a slice thickness of 1.25-mm. These findings were highly suggestive of myocardial ischemia. Then, we promptly conducted coronary angiography, and confirmed the presence of a severe stenotic lesion accompanied by coronary flow delay in the mid-portion of the LCX artery (Fig. 3a). We deployed a drug-eluting stent there, and achieved favorable vascular dilatation and coronary blood flow (Fig. 3b). Creatine phosphokinase was increased up to 377 IU/L after coronary intervention. Her

Table 1 Laboratory data on admission

post-procedural clinical course was stable and she was safely discharged 7 days after admission.

Discussion and conclusions

ACS, including NSTE-ACS and ST elevation myocardial infarction, is usually due to an acute thrombotic occlusion of coronary arteries, associated with atheromatous plague rupture or erosion. ACS is associated with a markedly impaired prognosis and requires immediate treatment [3]. The 2014 AHA/ACC guidelines state that the goal of immediate treatment of patients with NSTE-ACS is to provide relief from ischemia and prevent the recurrence of adverse ischemic events [4]. Differential diagnosis of NSTE-ACS includes nonischemic cardiovascular causes of chest symptoms (e.g. aortic dissection, expanding aortic aneurysm, pericarditis, pulmonary embolism), which are usually life-threatening illnesses. Therefore, establishing an accurate diagnosis of acute chest symptoms without delay is of marked importance to start treatment promptly. In NSTE-ACS, ECG change suggestive of ischemia such as ST depression, transient ST-elevation, or new T-wave inversion is often present and associated with elevated cardiac troponin. However, a normal ECG does not exclude NSTE-ACS and occurs in 1 to 6% of those patients [2]. A normal ECG may be associated with LCX or right coronary artery lesions, which can be electrically silent. For these reasons, NSTE-ACS is sometimes difficult to accurately diagnose,

Ν	141 mmol/dL	тсн	195 mg/dL
к	3.7 mmol/dL	TG	91 mg/dL
Cl	107 mmol/dL	HDL-C	40.4 mg/dL
BUN	10.9 mg/dL	LDL-C	139.7 mg/dL
Cre	0.59 mg/dL		
Amy	64 IU/L	BNP	17.2 pg/mL
СРК	59 IU/L	Тгор Т	(+)
AST	15 IU/L		
ALT	10 IU/L	WBC	13,180 /μL
LDH	222 IU/L	RBC	465x10 ⁴ /μL
ALP	346 IU/L	Hgb	14.7 g/dL
T-Bil	0.37 mg/dL	Hct	43.3 %
CRP	0.1 mg/dL	PLT	25.7x10 ⁴ /μL
BS	121 mg/dL		
HbA1c	6.0 %	PT	107 %
ТР	5.8 g/Dl	ΑΡΤΤ	29.6 sec
Alb	3.7 g/dL	D-dimer	0.5 μg/mL

Amy amylase, AST aspartate aminotransferase, Alb albumin, ALP alkaline phosphatase, ALT alanine aminotransferase, APTT activated partial thromboplastin time, BNP brain natriuretic peptide, BS blood sugar, BUN blood urea nitrogen, CPK creatine phosphokinase, Cre serum creatinine, CRP C-reactive protein, HDL-C high density lipoprotein-cholesterol, LDL-C low density lipoprotein-cholesterol, Hct hematocrit, HbA1c hemoglobin A1c, Hgb hemoglobin, LDH lactate dehydrogenase, PLT platelet count, PT prothrombin time, RBC red blood cell count, T-Bil total bilirubin, TCH total cholesterol, TG triglyceride, TP total protein, WBC white blood cell count

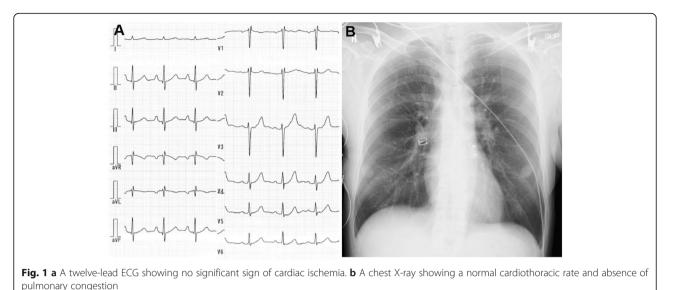

which often means that the encertunity to perform

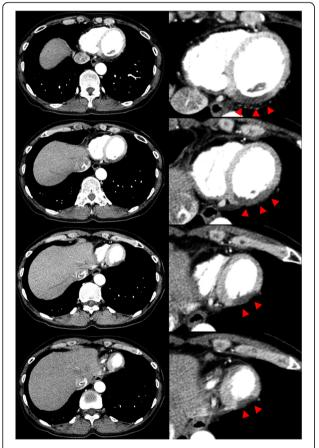

Fig. 2 Axial images of contrast-enhanced CT without ECG synchronization demonstrating reduced myocardial perfusion in the posterior walls (left panels). The magnified images of the heart corresponding to each of the left sided image (right panels). Arrowheads showing the area of reduced myocardial perfusion

which often means that the opportunity to perform reperfusion therapy in a timely fashion is missed. There may be marked potential, greater for NSTE-ACS than STEMI, to improve outcomes through earlier and more accurate diagnosis of ACS [5].

Coronary CT has become more popular due to marked advancements in its performance, and it is not exaggeration to say that this kind of imaging modality had become a gate-keeper for diagnosing coronary artery disease (CAD). Recently, myocardial perfusion CT has been emerging as one option for assessing the hemodynamic significance of CAD [6]. There is a report that shows the transmural extent and severity of myocardial hypoperfusion predicts long-term outcome in NSTE-ACS [7]. Adenosine triphosphate (ATP) stress contrast-enhanced CT can identify both ATP-induced myocardial ischemia and coronary artery stenoses in patients with stable CAD. Moreover, Coronary territory analysis revealed a significant correlation between the severity of coronary stenosis and myocardial blood flow [8]. In a previous report, CT perfusion images were obtained using the prospective ECG-gated dynamic acquisition mode triggered at a phase of 40% RR interval during the administration of contrast medium, and coronary CT angiography images were obtained with prospective ECG gating at a phase of 75% RR interval. ECG-synchronized CT is essential for the accurate evaluation of coronary arteries and perfusion images, but its test procedure is complicated and time-consuming and so it is inappropriate for use in the emergency department.

Conventional contrast-enhanced CT is commonly performed in the emergency department, and it is useful for diagnosing nonischemic cardiovascular life-threatening diseases. On the other hand, there is an opinion that Nomura et al. BMC Cardiovascular Disorders (2020) 20:244

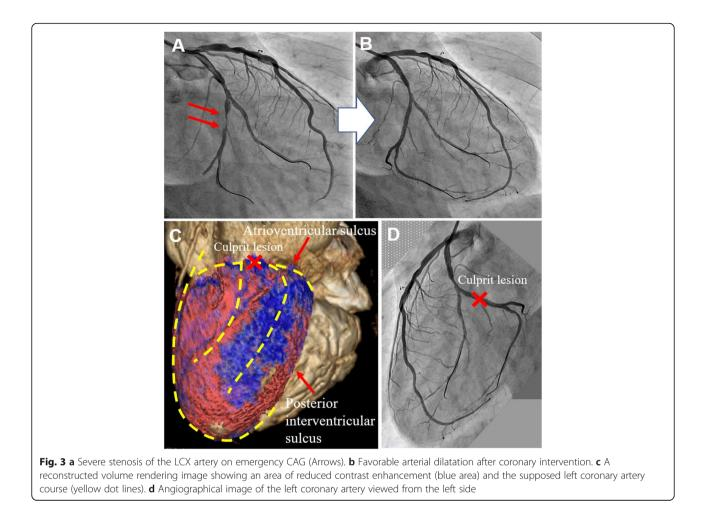

conventional contrast-enhanced CT without ECG synchronization is generally not to be useful for diagnosing CAD. However, it is a fact that there are several reports regarding the effectiveness of contrast-enhanced CT without ECG synchronization for the diagnosis of NSTE-ACS [9, 10]. These papers also say that in many institutions, conventional non-ECG-gated contrastenhanced CT is performed for patients with acute-onset chest pain to rule out aortic dissection, pulmonary thromboembolism, and other potentially fatal conditions. Our case is exactly one of representative cases in that issue. Because myocardial perfusion in our case was markedly reduced due to severe stenosis of the LCX artery, even conventional contrast-enhanced CT could clearly visualize the reduced myocardial perfusion despite the lack of synchronization with ECG. Thereby, we could make an early and accurate differential diagnosis of the acute chest pain. We reconstructed a volumerendering CT image afterwards. Moreover, we visualized the area with reduced contrast enhancement (blue area) and the supposed left coronary artery course (yellow dot lines) on the CT image (Fig. 3c) based on the angiographical image (Fig. 3d).

In common, artifacts on CT image such as a consequence of motion, misalignment, and beam hardening sometimes mislead an accurate diagnosis [11]. However, because both of the adjacent spine and aorta which were filled with contrast medium were not relatively close to the area of transmural perfusion defect (Fig. 2), we did not conduct beam hardening correction. As a result, the perfusion defect in our case was thought to be strongly supported by the ischemic change due to coronary stenosis in the LCX artery. Regarding the reason for the discrepancy between transmural perfusion defect on CT image and normal wall motion of the corresponding myocardium on UCG, we think coronary blood flow was significantly disturbed by the tight stenosis in the LCX artery, but its blood supplying area was too small to be detected by the finding of wall motion abnormality on UCG.

We diagnosed a patient with NSTE-ACS in whom contrast-enhanced CT without ECG synchronization was effective for visualization of reduced myocardial perfusion, suggesting IHD. Although the finding in this case is not a universal result, it may be useful to keep in mind that myocardial perfusion can be evaluated by conventional CT in the emergency department when we

encounter patients with acute chest symptoms and need to make an early differential diagnosis.

Abbreviations

ACS: Acute coronary syndrome; NSTE: Non-ST-elevation; ECG: Electrocardiography; CT: Computed tomography; PE: Pulmonary embolism; LCX: Left circumflex; IHD: Ischemic heart disease; CAD: Coronary artery disease; ATP: Adenosine triphosphate

Acknowledgements

None.

Authors' contributions

TN is the primary author of this paper. ST, KO, YS, NW, NK and TT made substantial editorial revisions to the manuscript. NK made major contributions to the conception and design. All authors read and approved the final manuscript.

Funding

No funding was obtained for this study.

Availability of data and materials

Data sharing is not applicable to this article as no datasets were generated or analyzed during the current study.

Ethics approval and consent to participate

The study was performed in accordance with the Declaration of Helsinki and approved by the institutional ethical board of Kyoto Chubu Medical Center.

Consent for publication

Written informed consent was obtained from the patient for publication of this case report and any accompanying images. A copy of the written consent is available for review by the Editor of this journal.

Competing interests

The authors declare that they have no conflicting interests.

Received: 25 April 2019 Accepted: 10 May 2020 Published online: 25 May 2020

References

- De Luca G, Suryapranata H, Ottervanger JP, Antman EM. Time delay to treatment and mortality in primary angioplasty for acute myocardial infarction: every minute of delay counts. Circulation. 2004;109:1223–5.
- Rouan GW, Lee TH, Cook EF, Brand DA, Weisberg MC, Goldman L. Clinical characteristics and outcome of acute myocardial infarction in patients with initially normal or nonspecific electrocardiograms (a report from the multicenter chest pain study). Am J Cardiol. 1989;64:1087–92.
- Kumar A, Cannon CP. Acute coronary syndromes: diagnosis and management, part II. Mayo Clin Proc. 2009;84:1021–36.
- Amsterdam EA, Wenger NK, Brindis RG, Casey DE Jr, Ganiats TG, Holmes DR Jr, et al. 2014 AHA/ACC guideline for the Management of Patients with non-ST-elevation acute coronary syndromes: a report of the American College of Cardiology/American Heart Association task force on practice guidelines. J Am Coll Cardiol. 2014;64:e139–228.
- Wu J, Gale CP, Hall M, Dondo TB, Metcalfe E, Oliver G, et al. Editor's choice impact of initial hospital diagnosis on mortality for acute myocardial infarction: a national cohort study. Eur Heart J Acute Cardiovasc Care. 2018; 7:139–48.
- Kurata A, Mochizuki T, Koyama Y, Haraikawa T, Suzuki J, Shigematsu Y, et al. Myocardial perfusion imaging using adenosine triphosphate stress multislice spiral computed tomography: alternative to stress myocardial perfusion scintigraphy. Circ J. 2005;69:550–7.
- Kuhl JT, Linde JJ, Kober L, Kelbaek H, Kofoed KF. The transumural extent and severity of myocardial hypoperfusion predicts long-term outcome in NSTEMI: an MDCT study. JACC Cardiovasc Imaging. 2015;8:684–94.
- Kurata A, Kawaguchi N, Kido T, Inoue K, Suzuki J, Ogimoto A, et al. Qualitative and quantitative assessment of adenosine triphosphate stress whole-heart dynamic myocardial perfusion imaging using 256-slice computed tomography. PLoS One. 2013;8:e83950.

- Watanabe T, Furuse Y, Ohta Y, Kato M, Ogawa T, Yamamoto K. The effectiveness of non-ECG-gated contrast-enhanced computed tomography for the diagnosis of non-ST-segment elevation acute coronary syndrome. Int Heart J. 2016;57:558–64.
- Mano Y, Anzai T, Yoshizawa A, Itabashi Y, Ohki T. Role of nonelectrocardiogram-gated contrast-enhanced computed tomography in the diagnosis of acute coronary syndrome. Heart Vessel. 2015;30:1–8.
- Mehra VC, Valdiviezo C, Arbab-Zadeh A, Ko BS, Seneviratne SK, Cerci R, et al. A stepwise approach to the visual interpretation of CT-based myocardial perfusion. J Cardiovasc Comput Tomogr. 2011;5:357–69.

Publisher's Note

Springer Nature remains neutral with regard to jurisdictional claims in published maps and institutional affiliations.

Ready to submit your research? Choose BMC and benefit from:

- fast, convenient online submission
- thorough peer review by experienced researchers in your field
- rapid publication on acceptance
- support for research data, including large and complex data types
- gold Open Access which fosters wider collaboration and increased citations
- maximum visibility for your research: over 100M website views per year

At BMC, research is always in progress.

Learn more biomedcentral.com/submissions

