## **CASE REPORT**

**Open Access** 

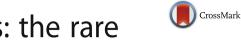

# One symptom, two arrhythmias: the rare and the even rarer

Florian Zauner<sup>†</sup>, Jan-Thorben Sieweke<sup>†</sup>, Stephan Hohmann, David Duncker, Christian Riehle, L. Christian Napp, Ulrike Flierl, Thorben König and Christian Veltmann<sup>\*</sup>

### Abstract

**Background:** Wolff-Parkinson-White (WPW) syndrome and idiopathic left ventricular tachycardia (ILVT) are rare and up to now the coexistence of both entities has rarely been reported.

In patients with ventricular preexcitation the underlying mechanism of paroxysmal tachycardia most likely is atrioventricular reentrant tachycardia (AVRT). However, without ECG documentation of the tachycardia diagnosis of the underlying mechanism cannot be made due to similar clinical presentation of AVRT and ILVT.

**Case presentation:** We report a case of a two-staged occurrence of two rare arrhythmias in a young adult, who was admitted to our hospital twice within 6 months because of paroxysmal tachycardia. WPW syndrome and ILVT as underlying arrhythmias have been diagnosed and were ablated successfully.

**Conclusions:** This case highlights the diagnostic defiance of rare tachycardia entities and the paramount importance of ECG documentation and analysis of all available tachycardia ECGs.

#### Background

Paroxysmal tachycardias with regular heartbeat in the young without structural heart disease are most commonly caused by atrioventricular-nodal reentrant tachycardia (AVNRT) and atrioventricular reentrant tachycardia (AVRT). Wolff-Parkinson-White (WPW) syndrome and idiopathic left ventricular tachycardia (ILVT) have a similar clinical presentation. This case highlights the diagnostic defiance of rare tachycardia entities especially in the preclinical setting.

#### **Case presentation**

A 41-year old male patient with an oligosymptomatic wide complex tachycardia was referred to the emergency department. The tachycardia was terminated by a 360 J DC-shock after unsuccessful administration of adenosine prehospitally. ECG documentation of the tachycardia was not available. The patient had no history of relevant comorbidities. Physical exam was unremarkable, the patient did not take

\* Correspondence: Veltmann.christian@mh-hannover.de

<sup>†</sup>Equal contributors

Department of Cardiology & Angiology, Hannover Medical School, Carl-Neuberg-Strasse 1, D-30625 Hannover, Germany any medication. Similar episodes with palpitations over several minutes and one syncope in the past were reported. Initial 12-lead ECG showed a shortened PR interval with prominent delta waves in I, II, aVL,  $V_4$ - $V_6$  and R/S transition at  $V_4/V_5$  suggesting a right midseptal pathway (Fig. 1). Diagnosis of WPW syndrome was established. Non-invasive cardiologic work-up did not show significant pathologies.

AVRT was suspected as the underlying mechanism of arrhythmia. Due to recurrent symptomatic paroxysmal tachycardias an electrophysiological study (EPS) was scheduled. An accessory pathway with bidirectional conduction in right-midseptal location was diagnosed and successfully ablated. After ablation no tachycardia could be induced by atrial and ventricular stimulation at rest and following isoprenaline infusion. The patient was discharged the next day.

Five months later the patient was admitted to the emergency department complaining about palpitations and dyspnea since the evening before. ECG showed a wide complex tachycardia (168 beats per minute (bpm); QRS duration 130 ms) with right bundle branch block (RBBB) morphology, left axis deviation and AV (atrioventricular) dissociation (Fig. 2a). Diagnosis of an ILVT was made. Following administration of Verapamil



© The Author(s). 2017 **Open Access** This article is distributed under the terms of the Creative Commons Attribution 4.0 International License (http://creativecommons.org/licenses/by/4.0/), which permits unrestricted use, distribution, and reproduction in any medium, provided you give appropriate credit to the original author(s) and the source, provide a link to the Creative Commons license, and indicate if changes were made. The Creative Commons Public Domain Dedication waiver (http://creativecommons.org/publicdomain/zero/1.0/) applies to the data made available in this article, unless otherwise stated.

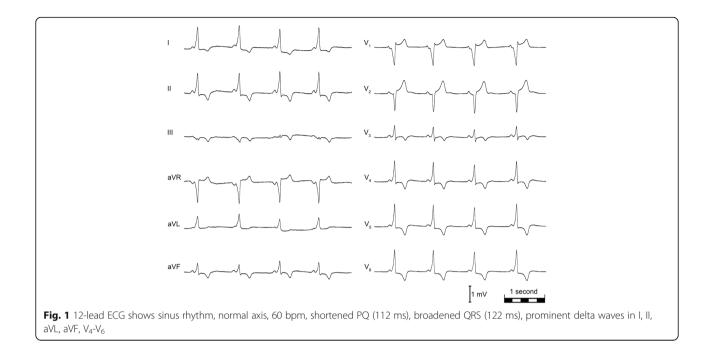

(cumulative: 240 mg p.o. and 40 mg i.v.) tachycardia slowed down and converted into sinus rhythm. After hospital admission the patient remained in sinus rhythm on Verapamil (120 mg sustained release b.i.d.) and was discharged 1 day later. EPS and ablation of ILVT was recommended. At scheduled ablation the patient presented the ECG of the index-tachycardia, which was terminated by DC-shock. This ECG showed the ILVT rather than the initially suspected AVRT.

In the EPS ILVT of the common type was induced by atrial burst-stimulation and radiofrequency ablation of the ILVT was performed. The patient showed normal AV conduction without signs of pre-excitation. Figure 2b displayed ECG after ablation of WPW syndrome and ILVT. There were no palpitations or symptoms during a follow up of 18 months.

#### **Discussion and conclusions**

Paroxysmal tachycardia is a common cause for emergency admission in adults. In young patients with a structurally normal heart, the most common cause is AVNRT, followed by AVRT. Especially in the presence of a delta wave in the 12-lead ECG, AVRT is most likely the mechanism of the paroxysmal tachycardias [1, 2]. However, determining the correct underlying rhythm might be challenging.

The present case offers an exceptional constellation, providing the consecutive occurrence of two rare arrhythmias with identical clinical presentation in a short time interval. Due to the history of tachycardia and a pathognomonic ECG for WPW syndrome we initially expected an AVRT as underlying mechanism.

At second admission ILVT was found, which is also predominantly found in young males without structural heart disease. The mechanism of this tachycardia is related to the Purkinje network with a macroreentry involving the anterior, posterior or septal fascicle of the left ventricle [3]. ILVT is an even more infrequent arrhythmia, which might be misdiagnosed as SVT with left axis deviation and RBBB, especially in case of 1:1 retrograde conduction to the atria.

Adenosine was applied without any effect. The origin of wide complex tachycardias can be ventricular or supraventricular. As shown in the present case, in hemodynamically stable patients, Adenosine can be used in regular wide complex tachycardias, to diagnose the mechanism or terminate the tachycardia [2].

Catheter ablation represents an efficient and safe therapeutic option for ILVT as well as in WPW syndrome [1, 2].

In summary, this case illustrates the defiance of differential diagnosis in patients without structural heart disease presenting with paroxysmal tachycardias with wide QRS complex. Diagnosis of ILVT is impossible without ECG documentation. Wide complex tachycardias with RBBB, left anterior fascicular block and a narrow/moderately widened QRS complex are suspicious for ILVT. This case shows the paramount importance of ECG documentation and analysis of all available tachycardia ECGs.

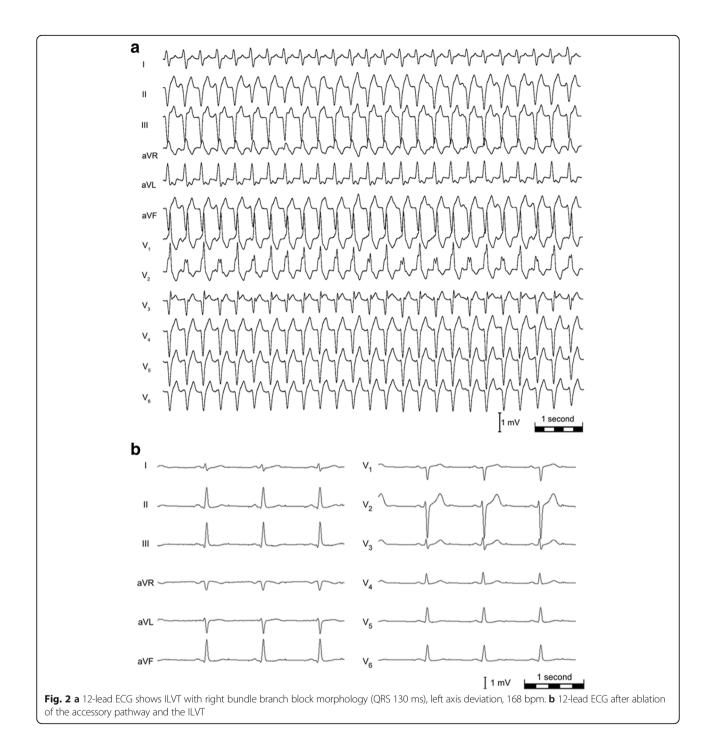

#### Abbrevations

AV: Atrioventricular; AVNRT: AV-nodal-reentrant tachycardia; AVRT: AV reentrant tachycardia; Bpm: Beats per minute; EPS: Electrophysiological study; ILVT: Idiopathic left ventricular tachycardia; RBBB: Right bundle branch block; SVT: Supraventricular tachycardia; VT: Ventricular tachycardia; WPW: Wolff-Parkinson-White

#### Acknowledgements

No acknowledgements.

#### Funding

No source of funding.

#### Availability of data and materials

All information supporting the conclusions of this article is presented in the article.

#### Authors' contributions

FZ and J-TS drafted equally the manuscript and figures. CR, DD, LCN, SH, TK, UF and CV critically revised the manuscript for important intellectual content. All authors read and approved the final manuscript.

#### Ethics approval and consent to participate

Not applicable.

#### Consent for publication

Written informed consent was obtained from the patient for publication of this case report and any accompanying images.

#### **Competing interests**

The authors declare that they have no competing interests.

#### **Publisher's Note**

Springer Nature remains neutral with regard to jurisdictional claims in published maps and institutional affiliations.

#### Received: 28 April 2017 Accepted: 7 September 2017 Published online: 12 September 2017

#### References

- Page RL, Joglar JA, Caldwell MA, et al. 2015 ACC/AHA/HRS guideline for the Management of Adult Patients with Supraventricular Tachycardia: a report of the American College of Cardiology/American Heart Association task force on clinical practice guidelines and the Heart Rhythm Society. J Am Coll Cardiol. 2016;67:e27–e115.
- Reddy CP, Sartini JC, Kuo CS. Paroxysmal ventricular tachycardia in Wolff-Parkinson-white syndrome: case report and review of the literature. J Electrocardiol. 1982;15(4):403–10.
- Ouyang F, Cappato R, Ernst S, et al. Electroanatomic substrate of idiopathic left ventricular tachycardia: unidirectional block and macroreentry within the purkinje network. Circulation. 2002;105:462–9.

# Submit your next manuscript to BioMed Central and we will help you at every step:

- We accept pre-submission inquiries
- Our selector tool helps you to find the most relevant journal
- We provide round the clock customer support
- Convenient online submission
- Thorough peer review
- Inclusion in PubMed and all major indexing services
- Maximum visibility for your research

Submit your manuscript at www.biomedcentral.com/submit

